Experience with Lymphangioma*

Van Cauwelaert Ph.** and Gruwez J. A.***

Department of General Surgery, A. Z. St. Rafaël, Leuven, Belgium

Summary

Lymphangioma is a rare and benign tumor, mostly encountered in childhood. Our experience extends to 21 patients, all of which were operated upon. Early radical excision in moderate forms or cervical locations and delayed excision or combined management in complex cervical forms are the more preferable way of treatment.

History and Ontogenesis Theories

Lymphangioma is a developmental defect of the vascular system. To date, the pathogenesis is still somewhat controversial. In the development of the lymphatic system, cell buds, representing the lymphatic primordium, are pinched off the venous channels and form a capillary network growing into different tissues.

At some stage of the development these primitive lymphatic sacs reunite with the venous system.

According to this centrifugal theory (Dowd, Goetsch, Sabin, Mc. Clure, Silvester, Godart) lymphangiomas develop when the primitive lymphatic sacs fail to re-establish venous communication. We have then a sequestration of lymphatic channels which have a certain growing potentiality.

The centripetal theory (Huntington, Kampmeier) aims that at a very early stage of foetal development (9–12 mm), mesenchymal slits appear in the reticulum of venous plexuses. By coalescence of these spaces, larger lymphatic cavities are formed which open secondarily into the venous system or

again, if this mechanism fails, induce cystic formation.

Recent experimental work on the early development of the lymphatic system by Van der Putte is of strong support for the centrifugal theory. A more or less regular series of small and blind ending outgrowths of the major embryonic veins form the early lymphatic system. The system is subdivided in four singular and twelve groups of primordia.

Except for some openings at the jugular subclavian junction all connections with veins disappear.

The primordial extensions grow out *centrifugally* and invade the surrounding tissues.

Finally, many regard lymphangiomas as harmartomas (Willis) i. e. an embryological tumor formed by an excessive growth of tissues in their normal location.

Frequency

Lymphangioma is a *rare* tumor and accounts for only 6% of benign tumors in childhood and for 5% of vascular growths. In a series of 152 benign necktumors only 4 lymphangiomas were listed.

Pathology-Forms

Three main forms of lymphangiomas exist.

 Capillary lymphangioma, an uncommon and insignificant lesion, appearing as an ordinary wart or a group of small vesicles. Histologically it consists of a network of spaces formed by small and medium sized vessels.

Reed at the VIth International Congress of Lymphology in Prague

^{**} Resident in Surgery, A. Z. St. Rafael, Leuven
*** Professor of Surgery, Katholieke Universiteit Leuven

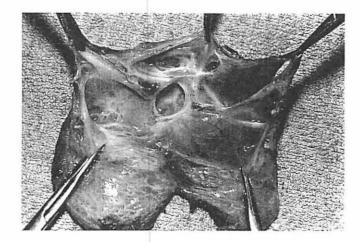

Fig. 1 Resection specimen of cystic hygroma: lobulated endothelial-lined lymphatic spaces

- 2. The second form is the cavernous lymphan-gioma. They occur usually in the skin and subcutaneous tissue, the salivary gland, tongue and lips, where they are responsible for macroglossia and macrocheilia. They are diffuse, spongy, compressible masses, the margins of which are often difficult to delineate. The microscopic appearance consists chiefly of multiple dilated lymph channels lined with single or multiple layers of endothelial cells. These tumors are noted for their invasive tendencies and they frequently penetrate underlying muscle and contiguous structures.
- The third form is cystic hygroma. It is the most frequent of the three forms and it develops in the neck, the axilla (Fig. 1) and the retroperitoneal region.

Less frequently it occurs in the mediastinum and the limbs, and rarely in bone, the wall of the gastrointestinal tract, the mesenterium, the omentum, the spleen, the pancreas or the liver and in the urogenital tract. Even in the heart a lymphangioma has been described and recently we came across a case of lymphangioma of the parotic gland. The tumor is multicystic, and the thin walled cysts are lined by lymphatic endothelium.

Bill and Sumner support the theory that the three forms of lymphangiomas are basically similar entities and that their morphologic differences are related to their anatomic

location. In lips, cheek and tongue, limited expansion is possible and the cavernous form is induced. In the axilla, neck and chest wall areas with loose fatty tissue permit relatively unlimited dilatation and cystic hygroma occurs.

Some authors classify the following other tumors as lymphangioma:

- 1) Lymphangio-haemangioma
- 2) Lymphangio-lipoma
- 3) Lymphangiosarcoma
- 4) Lymphangioma of bone

This disease has other names like "Vanishing bone", "Phantom bone", multiple lymphangiectasis of bone. The X-ray appearance is diagnostic and scintigraphy is very helpful in locating the lesion. Osteolysis is slowly progressive and results in complete disappearance of bone after months or years. (The authors presented three cases in extenso at the IVth International Congress of Lymphology). Fig. 2—3).

It is worthwhile to mention two other related conditions:

 Lymphangiomyomatosis of the lung and the mediastinum. A chronic progressive disease encountered in middle-aged females, often associated with chylothorax, hormonodependant and carrying a very poor prognosis of a mean survival rate of 18 months.

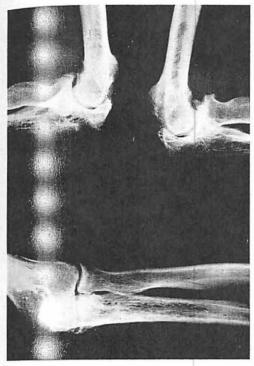



Lymphangioma of bone: (Fig. 2) Radiographic and (Fig. 3) scintigraphic appearance

 Lymphangiomatosis of liver and spleen with bone involvement has a similar poor prognosis.

We collected 21 cases of lymphangiomas, the distribution of which among the different forms is mentioned on the following table.

	21	PATIENTS	
Lymphansioma capillare			1
Lymphangioma cavernosum			4
Lymphangioma cysticum			8
Mixed for a (cavern. + cyst.)			4
Lipo-lymphangioma			1
Lymphangioma of bone			3

Symptoms and Diagnosis

Usually the diagnosis is obvious: an abnormal mass progressively increasing in size, translucent and sometimes rapidly enlarging as a consequence of bleeding or infection.

In a little girl with a large lymphangioma of the axilla, puncture for biopsy was followed by infection with rapid enlargement of the tumor.

A number of symptoms depend on the location of the tumors and rare clinical pictures belonging to the chylous syndromes can occur.

One of our patients, a young woman, presented with vulvar chylorrhea. Investigation brought about a huge cavernous lymphangioma of the pelvis. (Fig. 4)

Lymphangioma is often a disease afflicting children as can be concluded from our series where 65% of the patients appeared in the pediatric age group.

PATIENTS	
7	33%
11	55%
2	10%
3	14%
5	24%
	7 11 2 3 5

Rate of occurence related to age

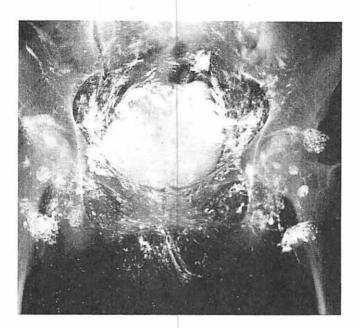

Fig. 4 Lymphangiography in a case of vulvar chylorrhea due to cavernous lymphangioma of the retroperitoneum and the pelvis.

The different locations in 453 patients which is a review of the literature, compared with our own 21 patients are listed in the following table.

Location	Literature	Own pt.	
Neck	39%	20.00	
Head	20%	30%	
Axilla	13%	25%	
Trunk	8%	10%	
Limb	11% .	15%	

Anatomical distribution

Associated Developmental Pathology

Six of our patients showed other associated pathology as: dysmaturity, microcephaly, low implantation of the ears, mental retardation, large hiatus hernia, pubertas tarda, eosinophilic granuloma-lesions, angiofibroma, haemangioma, liposarcoma, fibro-lipo-haemangioma and a gastric haemangioma.

Treatment

The goals of the treatment are (1) eradication of the lesion and complete healing; (2) absence of morbidity and mortality; (3) good esthetic result.

- Spontaneous remission did not show in our patients.
- Sclerosing injections were used by us for a very mild recurrence after resection in the patient with vulvar lymphorrhea.
- 3. Radiation can be dangerous and in our series we have a possible example of neoplastic potentialization. In a man of 30 years who initially had an angiofibrom of the right thigh which was treated by resection and radioactive gold seeds implantation recurrences occurred and the man finally ended up with a presacral liposarcoma and metastases.
- 4. Incision and drainage may be used as a temporary measure to overcome lifethreatening situations. In one case of our series with extensive lymphangioma of the neck, cheek and mouthfloor, this way of treatment had to be applied after partial resection of the tumor.
- 5. Surgical excision seems to be the most reliable form of therapy and should be used at the earliest opportunity. Many patients have to be operated upon several times as is listed in the next table. (Fig. 5–6).

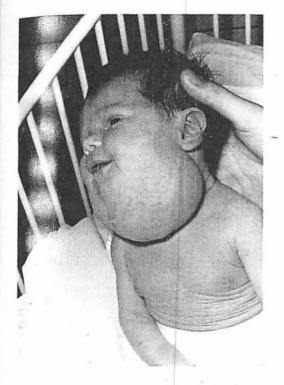



Fig. 5-6 Huge cervical cystic lymphangioma and morphological result, several years after excision.

1 operation	16 pts.
2 operations	3 pts.
3 operations	1 pt.
4 operations	2 pts.

Number of operations per patient

For large lymphangiomas a multistage procedure can be preferable.

Complications of surgery essentially are damage to nerves, lymphedema of the surrounding tissues, lymphocele formation or lymphorrhoe are other possible complications.

In our series we encountered complications in 4 patients: partial facial nerve paralysis in two, right phrenic nerve paralysis, shoulder paresis, Claude Bernard Horner syndrome and hoarseness in a third and a neurinoma in the scar of a fourth patient.

Conclusion

Allthough a benign condition, lymphangioma can be puzzling in regard to the histology and the radical treatment. Especially large, infiltrating forms in the head and neck region of infants, represent a challenge for radical cure without morbidity. We are convinced that an eclectic attitude comprising early radical excision in moderate forms or non cervical locations and delayed multistage excision or combined management in complex cervical forms, is mandatory.

Literature

- 1 Asch, M. J., A. H. Cohen, T. C. Moore: Hepatic and splenic lymphangiomatosis with skeletal involvement. Rep. of a case and review of literature. Surgery, Aug. 76 (1975) nr. 2, 334.
- 2 Aube, D. T., G. Fine: Cardiac lipoma and lymphangioma. Report of a case. Am. Heart 86 (1973) 227.

- 3 Bill, A. A., D. S. Sumner: A unified concept of lymphangioma and cystic hygroma. Surg. Gynec. and Oberstetrics (1965) 79.
- 4 Bradic, I., M. Pazini: Beitrag zur Klinik der cervico-mediastinalen Hygrome bei Kindern Zeitschr. für Kinderchirurgie Grenzgebiete 4 (1967) Heft 1, 1
- 5 Brands, Th., G. Wittig: Klinik und Strahlentherapie der Hämangioma und Lymphangioma. Med. Welt 25 (1974) Heft 42, 1697.
- 6 Burke, M. F. e. a.: Fetal axillary lymphangioma complicating breech delivery. Br. J. Obstetr. Gynecol. 82 (1975) 585-587.
- 7 Chait, D., A. J. Yonkers, G. Beddoe, C. Yarington: Management of cystic hygromas. Surg. Gyn. Obstetr. 139 (1974) 55.
- 8 Dowd, C. N.: Hygroma cysticum colli: its structure and etiology. Am. Surg. 58 (1913) 112.
- 9 Drago, J., W. De Muth: Lymphangioma of the stomach in a child. The Am. Journ. of Surg. 131 (1976) 605.
- 10 Epstein, S., R. Bernan: Mesenteric and pancreatic lymphangioma presenting as a right adnexal mass. Am. J. Obstetr. Gynecol. 121 (1975) 1117-1118.
- 11 Gilsanz, V. e. a.: Multiple lymphangioma of the neck, exilla, mediastinum and bones in an adult. Radiology 120 (1976) 161-162.
- 12 Godart, S.: Embryological significance of lymphangioma. Arch. Dir. Childh. 41 (1966) 204.
- 13 Goetsch, E.: Hygroma colli cysticum and hygroma axillare; pathology and clinical study and report of twelve cases. Arch. Surg. 36 (1938) 394.
- 14 Grandval, C.: Diffuse lymphangiomatosis chylothorax — surgical treatment. Abstracts VIth International Congress of Lymphology, Prague, 1977.
- 15 Gund, W. e. a.: Lymphangiom des Duodenums Fortschr. Röntgen 121 (1974) 252–254.
- 16 Harkins, G. A., D. C. Sabiston, Baltimore: Lymphangioma in infancy and childhood Ped. Surgery 47 (1960) 811
- 17 Ionescu, G. O. e. a.: Infantile giant mediastinal cystic hygroma. J. of Pediatric Surgery 11 (1976) 3.
- 18 Karp, E. und S.: Zystischen Lymphangiom der Milz bei einem 15 jährigen Jungen. Fortschr. Röntgenst. 125 (1976) 83-84.
- 19 Kittredge, R. D., N. Finly: The many facets of lymphangioma. Am. J. Roentgenol. 95 (1965) 56-66.
- 20 Koerter, K.: Uber Hygroma cysticum colli congenitum Verh. Phys. Med. Ges. Würzburg. 3 (1872) 44.
- 21 Kruglik e. a.: Lymfangiomyomatosis. Radiology 120 (1976) 583–588.
- 22 Katarna, A.: Value of lymphangiography in the

- diagnosis and treatment of lymphangioma. Neoplasma 22 (1975) 81-90.
- 23 Lam, A., J. Ternberg: Cystic lymphangioma of the cecum with ileo-caecal intusseption. Am. Surg. 41 (1975) 648-649.
- 24 Mc. Clure, C. F., C. F. Silvester: A comparative study of the lymphatico-venous communications in adult marmots. Anat. Rec. 3 (1909) 534.
- 25 Monchet, A. e. a.: Lymphangiome kystique retroperitoneal a contenu chyleux opacifie par lymphographie. Chirurgie 101 (1975) 68-73.
- 26 Munro, I. R. e. a.: Lymphangioma Plastic and reconstructive surgery, 56 6, 43.
- 27 Nish and Nish: Chstic Hygroma in children. A report of 126 cases. J. of Ped. Surgery 9 (1974) 2.
- 28 Pouliadis, G. P., J. Wellower, W. Wirth: Diffuse lymphangiomyomatosis. Lymphography 9 (1976) 28–35.
- 29 Rowitch, M. M.: Radical treatment of massive mixed angiomas in infants and children. Am. Surg. 134 (1951) 228.
- 30 Sabin, F. R.: The origin and development of the lymphatic system. John Hopkins Hosp. Rep. 17 (1916) 347.
- 31 Shivdev, S., M. L., Baboo, I. C. Pathak: Cystic lymphangioma in children: report of 32 cases including lesions at rare sites. Surgery 69 (1971) nr. 6, 947-951.
- 32 Silverstein, E. F., e. a.: Pulmonary lymphangiomyomatosis. Amer. J. Roentgenol. 120 (1974) 832.
- 33 Stambolis, Chr.: Zur Pathologie und Klinik der generalisierten Lymphangiomyomatose. Deutsche medizinische Wochenschrift 44 (1975) 31.
- 34 *Steiner G. M., e. a:* Lymphangiomatosis of bone. Radiology 93 (1969) 1093–1098.
- 35 Vaittinen, E.: Lymphangiomatous omental cyst. Acta Chir. Scand. 140 (1974) 429.
- 36 Van der Putte, S. C. J.: The early development of the lymphatic system in mouse embryos. Acta Morphologica Neerl. Scand. 13 (1975) 245-286.
- 37 Virchow, R.: Die krankhaften Geschwülste. Berlin: A. Hirschwald, 1863, 170.
- 38 Wernher, A.: Die angeborenen Kysten-Hygrome und die ihnen verwandten Geschwülste in anatomischer, diagnostischer und therapeutischer Beziehung Giessen. Vater: G. F. Heyer, 1843, 76.
- 39 Whimster, I. W.: The Pathology of lymphangioma circumscriptum. British Journal of Dermatology 94 (1976) 473.
- 40 Willis, R. A.: Pathology of tumors. Butterworths and Co Ltd. London 1967, 4th Ed. 728-729.
- 41 Zdichynec, P.: Lymphangioma glandulae parotis and diabetes mellitus. Abstracts VIth International Congress of Lymphology, Prague 1977.
- 42 Zilko, P. J., e. a.: Lymphangioma of the colon causing protein loosing enteropathy. Dig. Diseases, 20 11, 1076.

Dr. Ph. van Cauvelaert, Dept. of General Surgery, A. Z. St. Rafaël, Capucijnenvoer 35, 3000 Leuven, Belgium