# THE IMPORTANCE OF VOLUMETRY, LYMPHSCINTIGRAPHY AND COMPUTER TOMOGRAPHY IN THE DIAGNOSIS OF BRACHIAL EDEMA AFTER MASTECTOMY

E. Göltner, P. Gass, J.P. Haas, P. Schneider

Department of Gynecology and Obstetrics and the Department of Radiology, Städtische Kliniken, Lehrkrankenhaus, Fulda, West Germany

### **ABSTRACT**

Arm volumes of 360 patients with breast cancer were determined by a new optoelectronic technique. About 42% developed swelling of the arm after modified radical mastectomy which varied from mild (edema-volume 150-400ml), moderate (400-800ml), to severe (more than 800ml) lymphatic edema. Lymphscintigraphy and computer tomography of the arms was also studied in different grades of lymphatic edema.

Two years after operation and telecobalt-irradiation, one half of the patients without arm edema showed marked signs of a decreased capacity of lymphatic transport. In patients with severe lymphatic edema, the dynamic as well as the static evaluation of the lymphscintigrams revealed delayed transport, lack of radioisotope accumulation in the axillary region and notable congestion in the upper arm and forearm. Computerized tomography displayed a shift of fluid volume in the epifascial and subfascial tissue compartments and detected progressive structural changes in the soft tissue. Moderate edema not only increased the epifascial but also the subfascial compartments. In severe postmastectomy arm lymphedema, however, expansion of the epifascial space was paradoxically sometimes associated with a decrease in the subfascial compartment.

A common complication of treatment of carcinoma of the breast is swelling of the arm. The following report summarizes our experience with three new diagnostic methods for identifying and assessing brachial edema after mastectomy: optoelectronic volumetry, lymphscintigraphy and computer tomography.

# MATERIALS AND METHODS

This study includes 120 women (average age of 58.5 years), with Stage I-III breast cancer (T1-3, NO-2, MO; right breast 58, left 62). The volume of the arm was measured in each patient using optoelectronic volumetry before surgery (modified radical mastectomy), using the method devised by Fischbach and Göltner (3,6). The measurement was repeated betwen the 10th and 14th day of the postoperative period. Between 5 and 35 lymph nodes were removed at operation. Pathological investigation (Prof. Dr. R. Bässler, Pathologisches Institut der Städt. Kliniken Fulda) revealed that the carcinoma had invaded the axilla in 68 patients (56.7%). After excision, 2 drains were positioned in the axilla. These were removed between the 4th and 8th postoperative day when the wound secretions had ceased to be bloody and were minimal.

Brachial volume determinations were carried out in 40 patients (average age 56

Table 1						
Reproducibility of Arm Volume Measurements Determined by Optoelectronic Volumetry*						
l arm, 25 measurements with arm in fixed device	1670	± 4.6ml	-	± 0.28%		
1 arm, 25 measurements with arm repositioned each time	1675	± 8.9ml	-	± 0.53%		
l arm, repositioned each time measured by 25 persons	1673	± 9.5ml	-	± 0.62%		
100 arms of 50 healthy persons 21 years 167.3cm/60.1kg	1472	± 133.0r	nl			
*Area measured: 40cm proximal from	the ulna	r styloid	proce	ess.		

years), with carcinoma of the breast (T2-3, N1-2, MO; right breast 19, left 21) before, during and after telecobalt follow-up radiotherapy. Radiotherapy began approximately 2 weeks after mastectomy. Tangential irradiation of the chest wall with 50 Gy and stationary irradiation of the lymph drainage system of the axilla with 60 Gy was performed in 25-30 sessions (Radiologisches Institut der Städt. Kliniken Fulda, Prof. Dr. J.P. Haas).

The brachial volume was also determined optoelectronically in 200 patients undergoing posttumor follow-up treatment (average age 55.1 years; right breast 99, left 101) on average 19.3 months after modified radical mastectomy and follow-up telecobalt irradiation. Preoperative and postoperative brachial volumes were not available.

We also assessed the brachial volume and performed isotopic scintigraphic determinations of the lymph system of the arms on the treated and untreated sides in a further 54 patients using the method described by Weissleder (2.10.11). 1mCi Tc-99m-labeled human albumin in the nanocolloid form was injected into the second interdigital space in both hands and the clearance of the colloid over the right and left axilla was monitored for one hour with a largefield camera. Dynamic curves were used to calculate the arrival time of the tracer, the percent storage activity of the axillary region for 1 hour and the percent retention of the colloid at the injection site

after 4 hours. The lymph drainage conditions in both arms were also recorded in static pictures, enabling qualitative as well as quantitative determination of the lymphscintigraphy.

Computer tomography (Somatom DR 3, Siemens, Erlangen) was also used to assess the epifascial and subfascial volume distribution in volumetrically-determined postmastectomy brachial edema of differing degrees of severity in a further 12 patients. This study was done by comparing the computer tomograms taken 16cm above and 8cm below the olecranon process on the treated and contralateral side.

# RESULTS

# **Volumetry**

Because traditional measurement of brachial volume with water displacement and tape measure are time consuming and imprecise, we developed an automated optoelectronic method. Reliable results are achieved rapidly with this method (measuring time 1 second) (3). The system evaluates the shadow of the arm using microprocessors.

Table 1 displays that the reproducibility of the values for the healthy arm is about 0.5%. This method, therefore, can be used to assess continually changes in arm volume during the treatment of carcinoma of the breast and compare the values with those of the healthy side. If the arm volume increases between 150 and 400 ml, edema is considered slight.

Table 2					
Incidence of Brachial Edema after	Modified				
Radical Mastectomy and Telecobalt	Irradiation				

Edema	Before Surgery [n = 120]	10-14 Days After Surgery [n = 120]	Immediately after Surgery and Irradiation [n = 40]	19.3 Months after Surgery and Irradiation [n = 200]	
Slight 150 - 400ml 0 12%		12%	35%	25%	
Moderate 400 - 800ml	0	0	10%	10%	
Severe Above 800ml	0	0	0	7%	
TOTAL	0	12%	45%	42%	

Increases between 400 and 800 ml, and more than 800 ml indicate moderate and severe edema respectively.

Pre- and postoperative brachial volumes were determined optoelectronically in 120 patients with carcinoma of the breast and summarized in *Table 2*. Two weeks after modified radical mastectomy, slight brachial edema was determined in 12% of the women. At the end of radiation treatment, 45% of the women had increases in brachial volume of more than 150ml, 35% having slight, and 10% moderate edema. Forty-two percent of the patients undergoing posttumor follow-up treatment had brachial edema (moderate to severe lymphostasis in 17%).

The patients undergoing radiation therapy were divided into two groups according to the changes in arm volume and the results are shown in Fig. 1. The left side of the figure shows women with values in the normal range (±150ml). Even in these women, a statistically significant increase in arm volume of 73ml was determined during irradiation.

The arm volume in the patients in the right of Fig. 1 increased much more during irradiation and values exceeded the normal range. Slight subsidence of swelling was observed in only a few patients.

# Lymphscintigraphy

This method is a noninvasive, lowrisk procedure for the determination of lymph kinetics and the severity of lymphostasis (9,10). Useful findings of arm scintigraphic investigations are summarized in *Table 3*. The clearance of the tracer can be monitored using dynamic curves. Our findings confirmed that the 4-hour retention value in the hand is not a useful variable in the determination of lymph dynamics. The static pictures enable the lymph collectors and regional lymph nodes to be assessed qualitatively, and the typical radiomorphological pathological storage pattern was observed.

Brachial volume measurements and arm scintigraphy carried out at the same time on the healthy and mastectomized side showed the following (Fig. 2): On the healthy side, the arrival time of the tracer was delayed by more than 16 minutes in 12% of the women. Reduced storage capacity in the axillary region was established in only 1 patient.

In this patient group 14 days after modified radical mastectomy, the arm on the operated side showed delayed lymph transport in 48% of patients, and markedly decreased axillary storage activity in 84%. The mean arm volume compared with the healthy side was only 32ml higher. There was no relationship between the arm volume and the number of lymph nodes removed or the quantitative lymphodynamic findings.

In patients without brachial edema, two years after operation and irradiation, a delayed isotope arrival time was

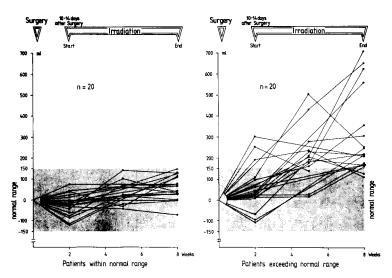

Fig. 1. Changes of arm volume after modified radical mastectomy and irradiation.

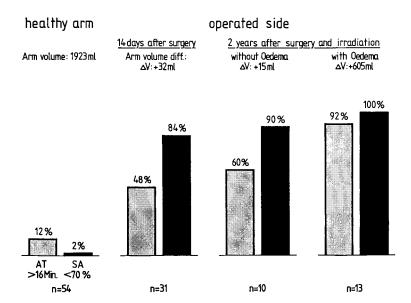

Fig. 2. Delayed arrival time (AT) and decreased axillary storage activity (SA) using brachial lymphscintigraphy after modified radical mastectomy.

observed contrary to expectations in 60%, and a decreased axillary storage activity was seen in 90%. Since these women did not develop brachial edema after operation, one would have expected many more to have normal lymphscintigraphic

measurements. A disturbance of axillary lymph drainage was found in almost two-thirds of women who did not have brachial edema which suggests that lymphostasis was compensated for in these individuals by alternative drainage routes.

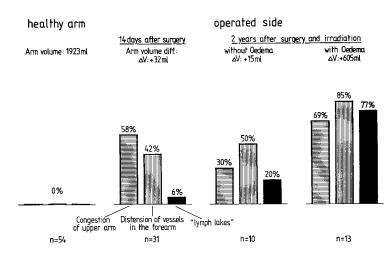

Fig. 3. Storage activities in lymph vessels in the upper arm and forearm at lymphscintigraphy after modified radical mastectomy.

#### Table 3

# Aspects of Brachial Lymphscintigraphy

# Quantitative:

- -Arrival time of tracer
- -Storage activity in axillary region
- -Amount retained at site of injection

#### Qualitative:

Cubital

 -Radiomorphological assessment of lymph ducts and their pathological storage structure:

Congestion in upper arm Distended vessels in forearm Lymph lakes

-Imaging of regional lymph nodes: Axillary Supra-infraclavicular

In patients with moderate and severe brachial edema, the arrival time was decreased in 92%, and in all patients the axillary storage capacity was reduced or the axilla showed lack of tracer. In these patients, clinical and lymph dynamic investigations revealed the typical picture of "decompensated lymphostasis."

The healthy arm was consistently used as the standard for the radiomorphologic assessment of the lymph ducts in the contralateral arm. As a result of the impairment of lymph drainage, marked retention of tracer was observed

2 weeks after surgery in 58% in the upper arm and 42% in the forearm, and "lymph lakes" were even seen in 6% (Fig. 3). Two years after surgery and irradiation, 30% of the women without brachial edema had lymphostasis of the upper arm and in half the lymphatics in the forearm were slightly distended. "Lymph lakes" were observed in 20% of patients. The static pictures in the women without arm swelling indicated the presence of "compensated lymphostasis" in 30-50%. In such patients, however, it is not clear whether a "lymph lake" indicates that "compensated lymphostasis" is bordering on "decompensation" (Fig. 4,5).

As with the decompensated lymphostasis, patients with severe brachial edema exhibited marked signs of upper arm/forearm lymphostasis in 70-85%. In 77%, leakage of tracer into the "lymph lakes" was observed, often accompanied by dermal backflow (Fig. 5).

In static images, we also assessed the axillary, supraclavicular and infraclavicular lymph nodes (Fig. 6). On the healthy side there was evidence of lymph node retention in all patients in the axillary region and in 20% of patients in the supraclavicular region. Postoperative retention of the tracer was observed in the axillary lymph nodes in 84% of patients. Lymph nodes in the supra-infra-

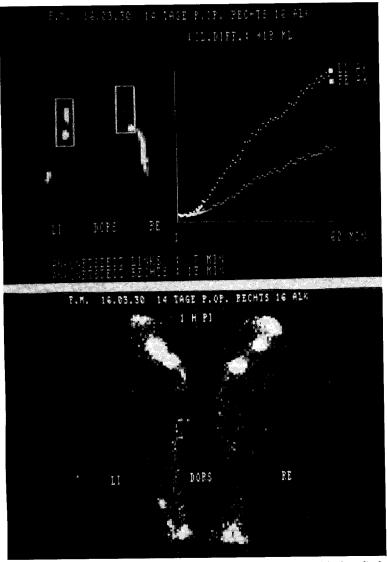

Fig. 4. Dynamic and static lymphscintigram 14 days after modified radical mastectomy. Note the decreased radioactive uptake in the right axilla (region of interest) during the first hour (above, upper right). Static images of arms (above, upper left) show distension of right arm lymphatics and decreased nodal uptake. Static images of forearms (below) show nearly normal distribution of tracer in lymphatics and orbital nodes (compare with Fig. 5).

clavicular region were demonstrated in almost 40% probably reflecting alternative drainage pathways, e.g., via cephalic lymphatics. In women without brachial edema, axillary lymph nodes were demonstrable in only 60% two years after treatment and the number of patients

with supra/infraclavicular storage remained unchanged.

In the presence of decompensated lymph drainage, lymph nodes were demonstrable in just under one third of the patients in the axillary region and in 23% of the patients in the supra/infraclavicular

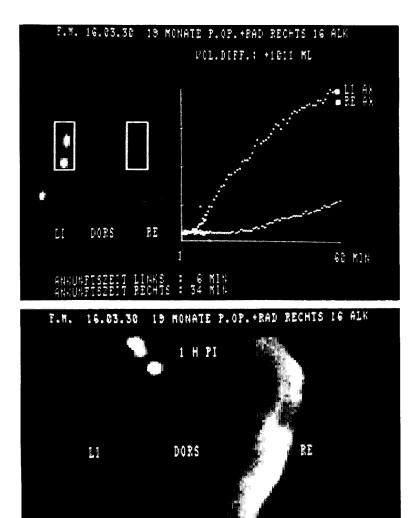

Fig. 5. Dynamic and static lymphscintigram 19 months after modified radical mastectomy and supplemental irradiation. Tracer transport on the right (RE) is further delayed with paucity of axillary nodal uptake (upper); and moreover, there are now large "lymph lakes" with tracer extravasation ("dermal backflow") in the abnormal forearm (below)(compare with Fig. 4).

region.

Because lymph is drained from the arm via the superficial and deep lymph duct systems, we chose computer tomography to study the epifascial and subfascial volume of distribution in postmastectomy patients (Table 4). Quantitative assessment was performed planimetrically, while the clinical evaluation included the

site of edema in the upper arm and forearm and soft tissue changes.

In the presence of slight brachial swelling, the epifascial area increases slightly in size (Fig. 7). Severe edema simultaneously affects both the epifascial and subfascial compartments. It is noteworthy that the epifascial surface of the upper arm and forearm increased by

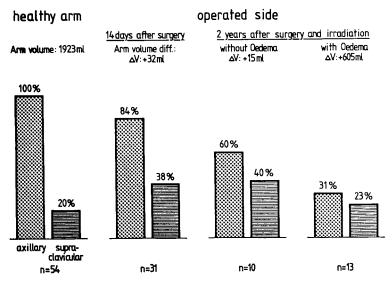

Fig. 6. Detection of axillary and supraclavicular lymph nodes at brachial lymphscintigraphy after modified radical mastectomy.

#### Table 4

# Aspects of Computer Tomography to Assess Lymphedema after Mastectomy

## Quantitative:

-Planimetric assessment of epifascial and subfascial areas

## Qualitative:

-Radiomorphological characteristics:

Commonest site of edema:

Upper arm - mediodorsal
Forearm - over the ulna
Tissue changes:

Thickening of skin/subcutis
Widening of lymph fissures
Formation of lacunae with fibrous
tissue
Dissociation of muscle fiber bundles
Muscular atrophy
Increase in cross-sectional area of vessels

44 and 67% respectively in the presence of severe edema. As the volume of the epifascial region increased, the subfascial region sometimes paradoxically decreased even when lymphostasis was severe. This fluid shift probably resulted from the rising pressure in the epifascial space causing maximum overstretching of the skin and thereby further compression of the subfascial compartment.

Edema usually occurs mediodorsally on the upper arm and over the ulna on the forearm. The typical tissue changes in lymphatic edema are thickening of the skin and subcutis, a distention of lymph fissures and the formation of lacunae with fibrous tissue. Even in the presence of moderate edema, fluid deposits can be identified in the subfascial space both between and in the bundles of muscle fibers. We also observed muscular atrophy with moderate and severe edema of large duration. A clear increase in the cross-sectional area of lymphatics was observed epifascially in all patients with severe arm edema. In extremely severe examples of edema, honeycombing and ring-like patterns of distribution suggest irreversible transformation of the edematous areas into connective-tissue-like structures (Fig. 8) (1,15,8).

### DISCUSSION

These investigations used three complementary methods to examine the path-ophysiology of brachial edema after mastectomy with and without irradiation. Each method provided different information. The immediate and delayed formation of brachial edema caused by surgical

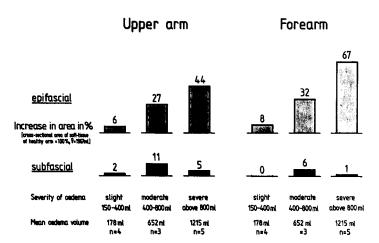

Fig. 7. Changes in cross-sectional area at computer tomography of the upper arm and forearm with different degrees of brachial edema after mastectomy.

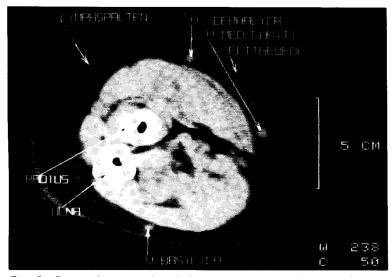

Fig. 8. Computed tomography of forearm in patient with severe lymphedema after modified radical mastectomy and post-operative irradiation. Note the thickened skin and distention of lymphatics in ring-like patterns and honeycomb formation.

and/or radiological damage to the axillary lymph system depended largely on the capacity of the lymph system and its ability to compensate with time (4).

Optoelectronic volumetry enables objective follow-up measurements to be made in clinical practice, and even to

detect slight swelling of the arm. The routine, early identification of brachial swelling is critical in the prognosis of arm lymphedema since early treatment facilitates prompt correction of a disturbed drainage of lymph (7). The present results document that a reduced capa-

city to transport lymph in the region of the axilla caused by surgery and irradiation is compensated for in only slightly more than 50% of patients. A progressive increase of moderate and severe brachial edema occurs in the first two years after treatment. The number of patients with slight arm swelling (which are commonly regarded as not in need of treatment) is still comparatively high at 25%. Thus, the incidence of subtle and overt brachial edema following the treatment of carcinoma of the breast still presents an ongoing challenge.

Although it is time-consuming and expensive, noninvasive lymphscintigraphy reveals functional disturbances in lymph kinetics and radiomorphological changes in lymph collectors at an early posttreatment stage. Nonetheless, even if the quantitative and qualitative results of scintigraphy are fully reviewed, this technique does not provide information for the individual patient insofar as the ability of the lymph drainage area to compensate with alternative routes of drainage. It is noteworthy that lymphostasis was compensated for in more than half of the women without brachial swelling who underwent lymphscintigraphy 2 years after surgery and irradiation. Nearly all patients, however, who manifest brachial edema had the typical signs of decompensation on scintigraphy (delayed arrival time, absence of storage activity in the axillary nodes, and marked signs of congestion in the lymph ducts).

With computer tomography, an expensive procedure, only shifts in the volume in the epifascial and subfascial tissue compartments can be assessed as well as changes in tissue structure. The latter, however, are only evident if the deterioration in lymph transport is far

advanced. This method is not suitable as a routine diagnostic procedure in these patients as it has a low benefit/cost ratio.

#### REFERENCES

- 1. Bruna, J: Diagnostik des Lymphoedems durch die Computertomographie. Öedem 1
- (1986), 117-119, peri-med-Verlag, Erlangen. 2. Coutureau, G, H Weissleder: Statische Lymphszintigraphie. Der Nuklearmediziner 7 (1984), 301.
- 3. Fischbach, JU, B Monter, E Goltner: Messungen von Armodemen durch optoelektronische volumetrie. Phlebol. u. Proktol. 15 (1986), 184.
- 4. Földi, M: Das Lymphoedem: Dtsch. Arztebl. 78 (1981), 1813. Postmastektomie-Lymphodem: Dtsch. med. Wschr. 107 (1982), 1899.
- Gamba, JL, PM Silvermann, D Ling, et al: Primary lower extremity lymphedema: CT diagnosis. Radiology 149 (1983), 218.
- 6. Göltner, E. JU Fischbach: Eine neue Meßmethode zur Erfassung von Armoedemen nach Brustkrebsbehandlung. Therapiewoche 36 (1986), 218.
- 7. Göltner, E, JU Fischbach, B Mönter, et al: Objektivierung des Lymphoedems nach Mastektomie. Dtsch. med. Wschr. 110 (1985), 949.
- 8. Hadjis, NS, DH Carr, L Banks, et al: The role of CT in the diagnosis of primary lymphedema of the lower limb.
  Am. J. Radiology 144 (1985), 361-364.

  9. Mostbeck, A, H Partsch, O Lofferer:
  Erfassung des Lymphtransportes durch die
- quantitative Isotopenlymphographie. Odem 1 (1986), 52, peri-med-Verlag, Erlangen.
- 10. Weissleder, H: Lymphszintigraphische Un-Armlymphoedem. tersuchungen beim Therapiewoche 35 (1985), 2448.
- 11. Weissleder, H, C Coutureau: Der Aussagewert der dynamischen und statischen Lymphszintigraphie beim Lymphoedem. Der Nuklearmediziner 7 (1984), 307.

Prof. Dr. E. Göltner Department of Gynecology and Obstetrics Städtische Kliniken Lehrkrankenhaus D-6400 Fulda WEST GERMANY